

Aesthetics

12/11/2020







'The term aesthetic means pertaining to beauty or to the improvement of appearance and this is often a prime goal of the clinician and patient when replacing missing teeth in anterior maxilla' Kumar et al,. 2014 p.612

Whilst more complicated procedures like implants require intense planning not just for the surgical intervention (placement of the implant) but to ensure the correct materials are chosen for their aesthetic values to ensure the appliance isn't rejected (Kumar et al., 2014), arguably this could be applied for 'simpler' procedures.

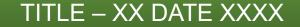



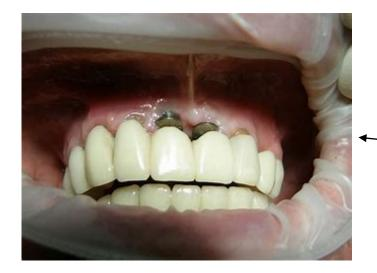

Implants visible
Grey Hue
Elongated crown length

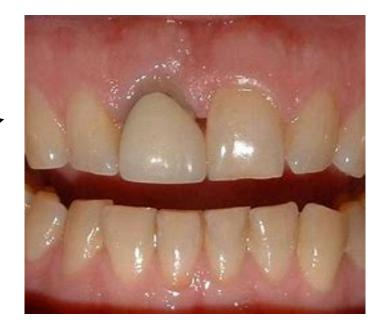

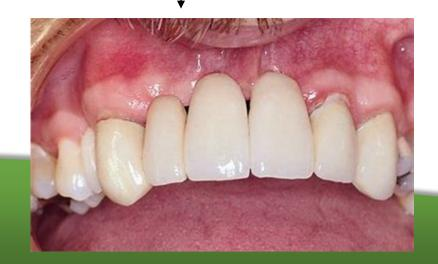

TITLE – XX DATE XXXX



Whilst this is a complex case as an implant retained denture some fundamental issues with basic aesthetics

- Yellowing of acrylic
- Different shades of dentition
- Lack of gingival margins/ flattened dentition (due to excessive pumicing?)

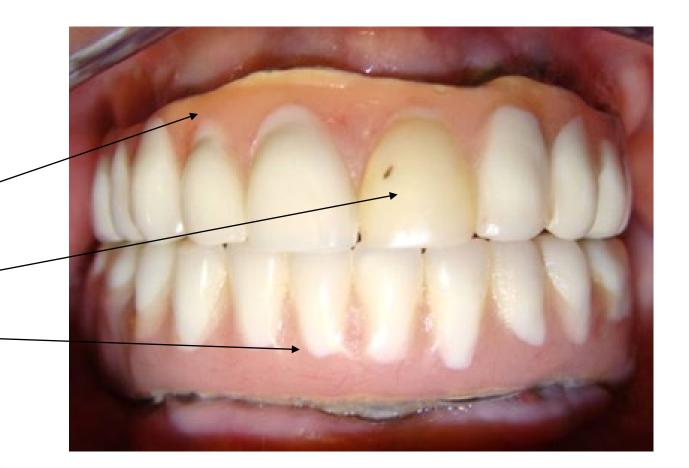

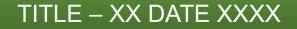



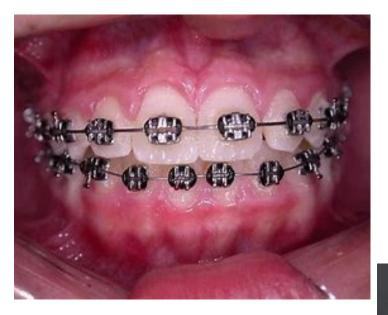

Highly visible metallic and acrylic components



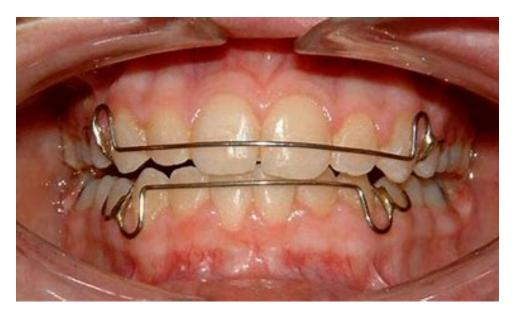

Faculty of Health & Wellbeing

TITLE – XX DATE XXXX



Ideal aesthetics?

Golden proportion/ratio: this is apparent in nature and used with the ratio of 1.618:1. this is used to calculate the 'correct' dimensions of the anterior dentition when viewed from the front.

However, studies conducted found various proportions on the general population, whilst the golden proportion is 'ideal' the majority of people don't fall into that category

Additionally other factors may influence, colour and shape of the teeth as well as the shape of the dental arch.

Also cultural, sociodemographic and individual preferences can impact (Aldegheishem et al, 2019).



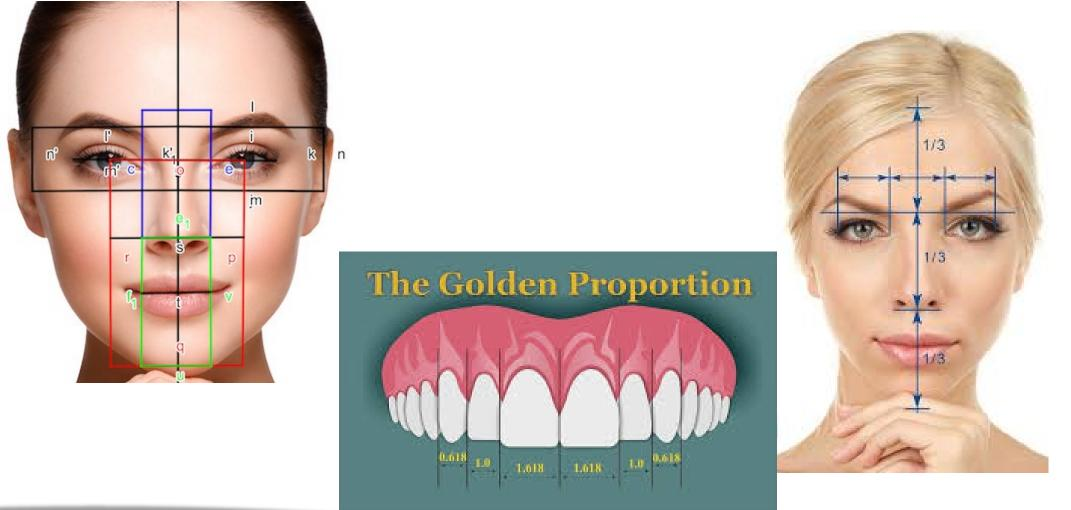

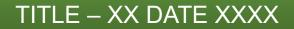



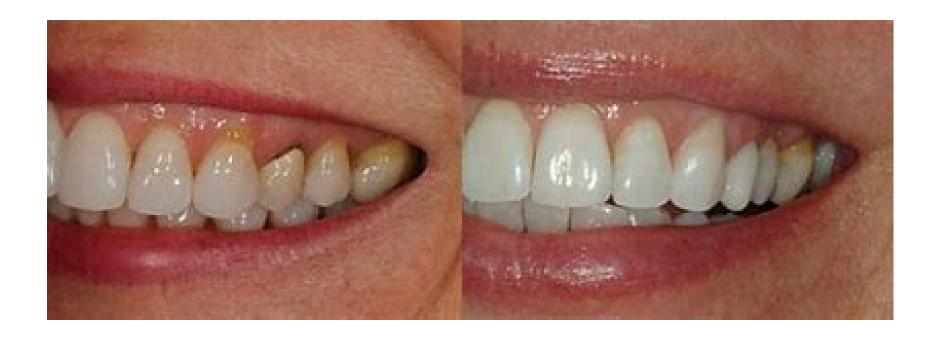

Left is a metal ceramic crown with a visible metal cervical area and short crown length Right- patient likely to have undertaken a whitening treatment (though may be light reflection) an all ceramic crown has been used to replace the metal ceramic

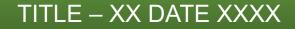



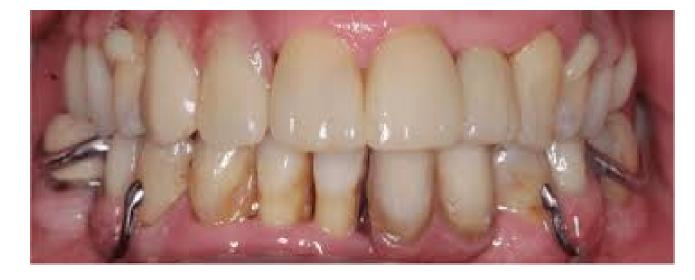

Whilst these are off different patients and there are some general aesthetic issues overall, some patients would prefer PEEK (CAD-CAM milled material) for the dentine coloured clasps

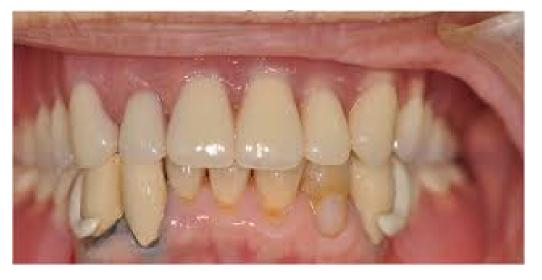

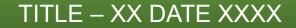



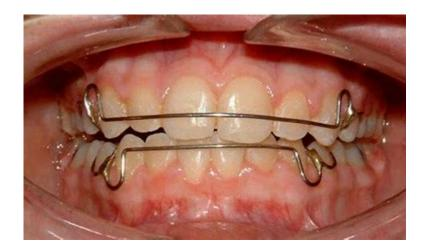

Metal visible on the mandible and maxilla Hawleycomparison to bonded retainer where it sits on the lingual or palatal aspect of the dentition and not visible or a vacuum formed retainer which is a clear material.

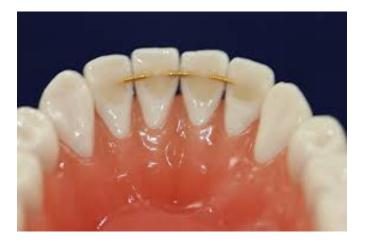

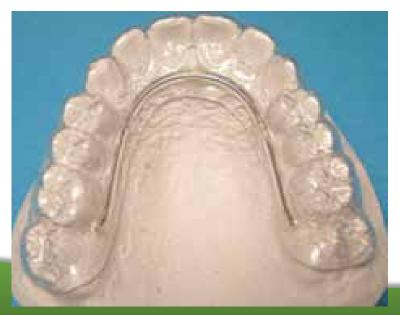

TITLE – XX DATE XXXX

Faculty of Health & Wellbeing

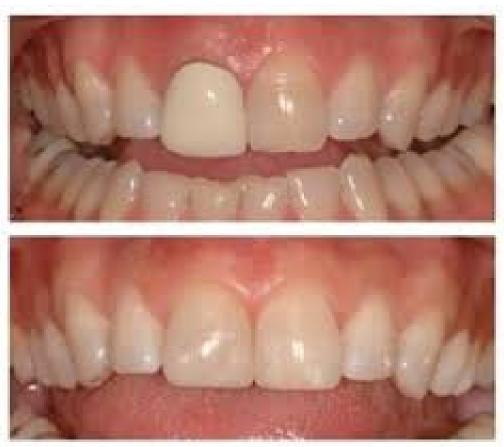

Examples of high end work-

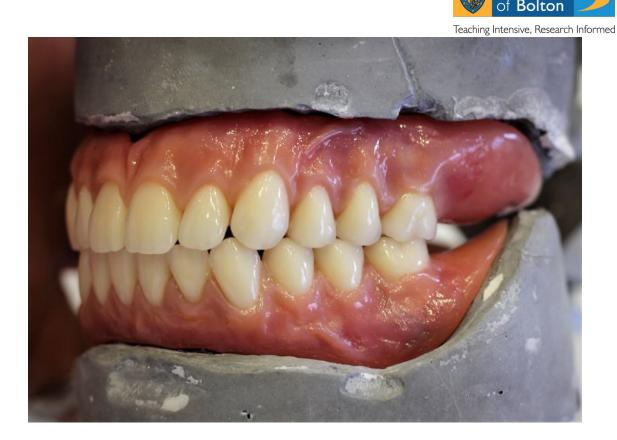

Crown: shade matching (to include internal staining) with surface characterisation Denture: includes contour and stippling with anatomy (fraenum's) with the addition of internal staining to mimic natural changes in shade of the mucosa. (denture Claire O'Brien)

TITLE – XX DATE XXXX

Faculty of Health & Wellbeing

niversi



Alhanoof Aldegheishem, Ambreen Azam, Ebtissam Al-Madi, Lujain Abu-khalaf, Bashayer Bani Ali, Lamyia Anweigi (2019), Golden proportion evaluation in maxillary anterior teeth amongst Saudi population in Riyadh, The Saudi Dental Journal, 31 (3), pp. 322-329.

Kumar, M. S. A., Pal, M. G. A. K., Mittal, M. M, and Rajesh, P. (2014) Achieving aesthetics in deficient anterior maxillary ridge with a modified screw retained prosthesis for Kennedy's Class III situation, *Medical Journal Armed Forces India*. 71, pp 612-615 <u>http://dx.doi.org/10.1016/j.mjafi.2014.04.006</u>





Teaching Intensive, Research Informed

